



# 天鄰沁陽骨科隊 Qinyang Orthopedic Team



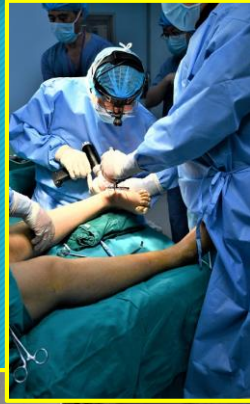

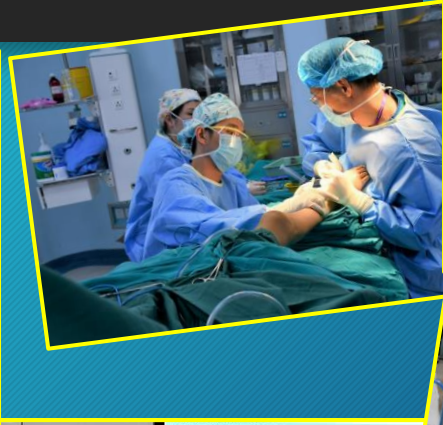

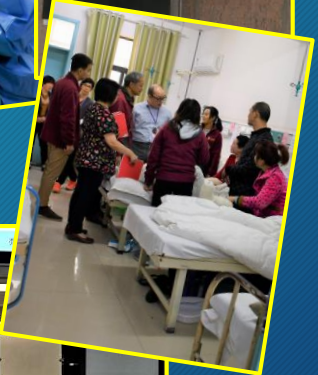

24.3.2019 - 4.4.2019





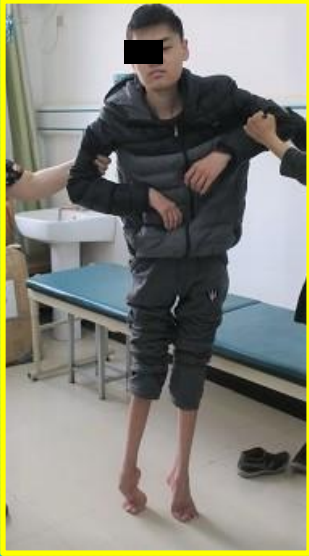

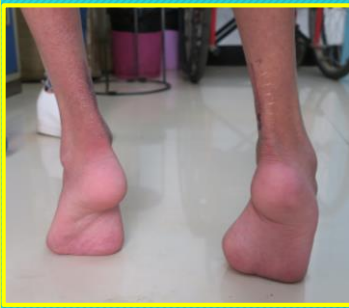

### 天鄰小檔案 HIS File

隊員人數 Team members: 27  
 新門診病人 New outpatient: 46  
 舊門診病人 Old outpatient: 52  
 住院病人 Inpatient: 41  
 手術病人 Surgery patients: 39  
 手術台數 Operations: 78  
 物理治療 Physic therapy pt: 45  
 職業治療 Occupational therapy: 2  
 支具 Braces: 66

患遺傳性神經退化病患者，雙足漸漸變形，  
 站立困難。  
 Patient with hereditary neuropathy with  
 progressive deformity of both feet.  
 Standing becomes difficult.



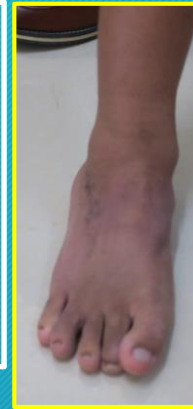

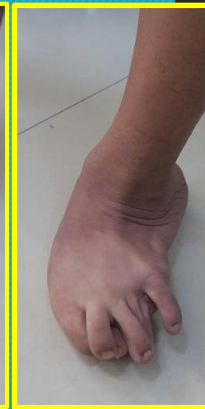

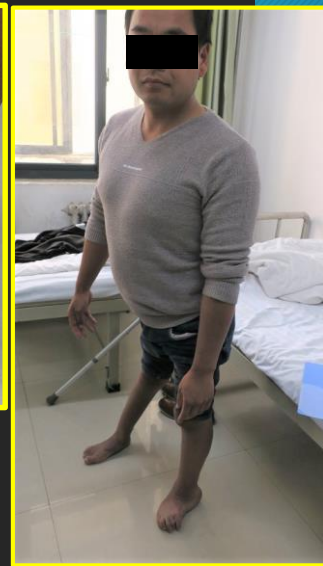

小兒麻痺後遺症病人，患雙側嚴重偏平足，右  
 足去年已經矯正，等候今年左足手術。  
 Patient with post-polio deformity  
 leading to severe flat foot. Right foot was  
 operated last year. Waiting for surgery on  
 the left foot.



[www.his-foundation.org](http://www.his-foundation.org)  
[HISFound@aol.com](mailto:HISFound@aol.com)



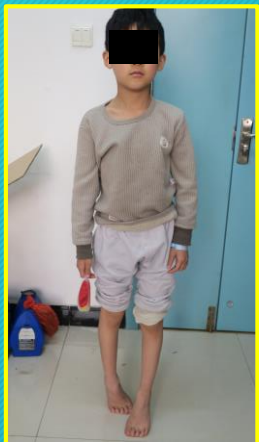

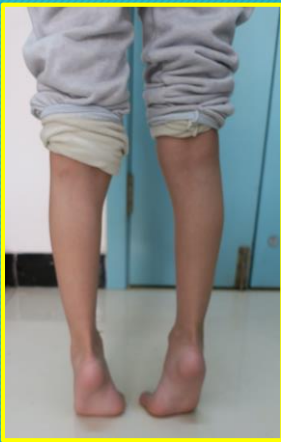

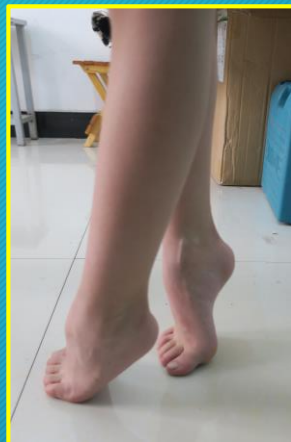

患肌肉營養不良症小童，雙馬蹄足  
 令走路困難。Patient with  
 Duchenne muscular dystrophy  
 and equinus deformity has  
 difficulty walking.

兩位不良於行的腦癱病人。  
 Two cerebral palsy patients  
 with difficulty ambulating.

