



音樂班 Music Class

河南省固始縣
Gushi, Henan



早操 Morning Exercises



勞作班 Craft Class

30 / 6 - 7 / 7 / 2018



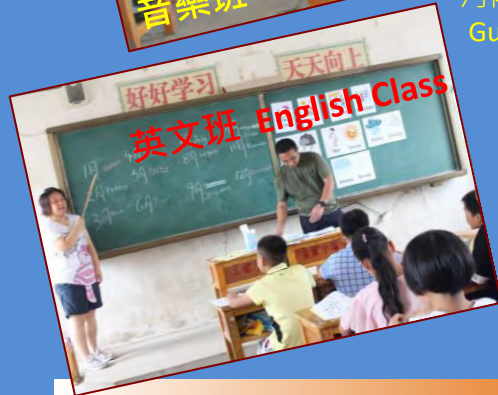

英文班 English Class

暑期兒童班 Children Summer Program

92位小學生參加了一個充滿德、智、體、羣、美
項目的兒童班

92 elementary school students had a week filled
with diverse types of programs



遊戲 Game

www.his-foundation.org HISFound@aol.com

英語老師培訓班 English Teacher Training Course

河南省安陽縣 Anyang, Henan

22 - 29 / 7 / 2018

82位初中及高中老師參加了英語培訓班
82 high school teachers participated in the
training course.





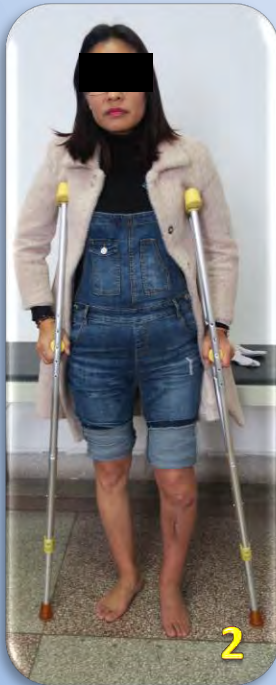

河南省大理市
Dali, Yunnan

9/9 - 21/9/2018
and
16/11 - 18/11/2018



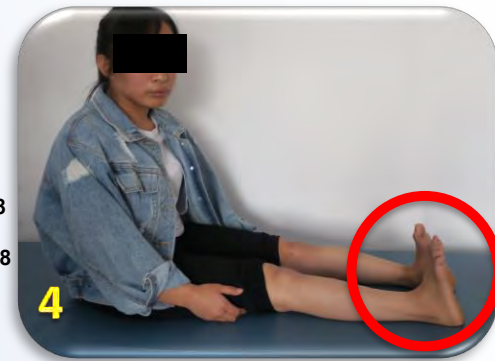

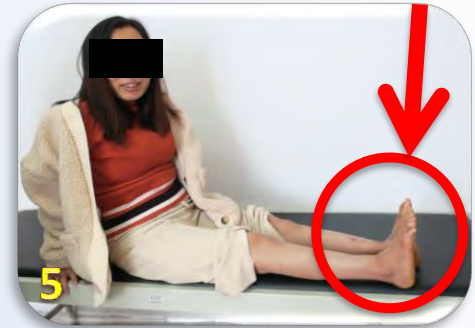

DALI ORTHOPEDIC MISSION 大理骨科隊

1,2 左腿因小兒骨髓炎引致脛骨生長不正常及變形。截骨手術後內翻已經矯正 Pediatric osteomyelitis led to impaired growth and deformity which was corrected after surgery

3 前女病人(中)雙足矯正後邀請我們參加她的婚宴 A former patient has surgical correction of her feet. She invites us to attend her wedding.

4,5 脊椎裂患者雙足向上翻，肌腱轉移手術後已經回復正常位置 Spina bifida patient with calcaneal deformity of both feet. The alignment of the feet were restored after tendon transfer.

6-10 患雙側馬蹄足病人站立時不能雙足放平，跟腱延長手術後可以正常地站立 Patient unable to stand with her feet flat. After lengthening of Achilles tendons, she was able to stand normally.

www.his-foundation.org HISFound@aol.com

