

21歲女士左肱骨骨折後變形，手術後恢復正常位置。

21-year old with deformity of the left elbow after fracture. The alignment was restored after surgery.



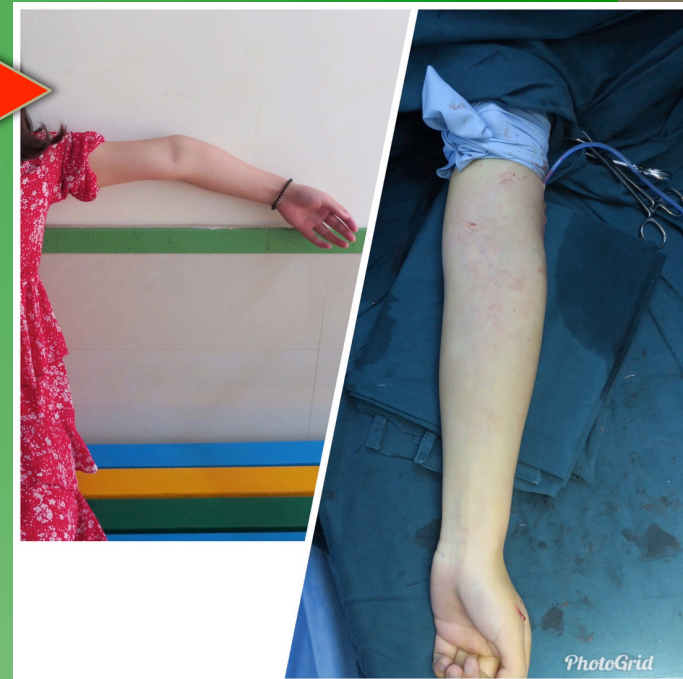

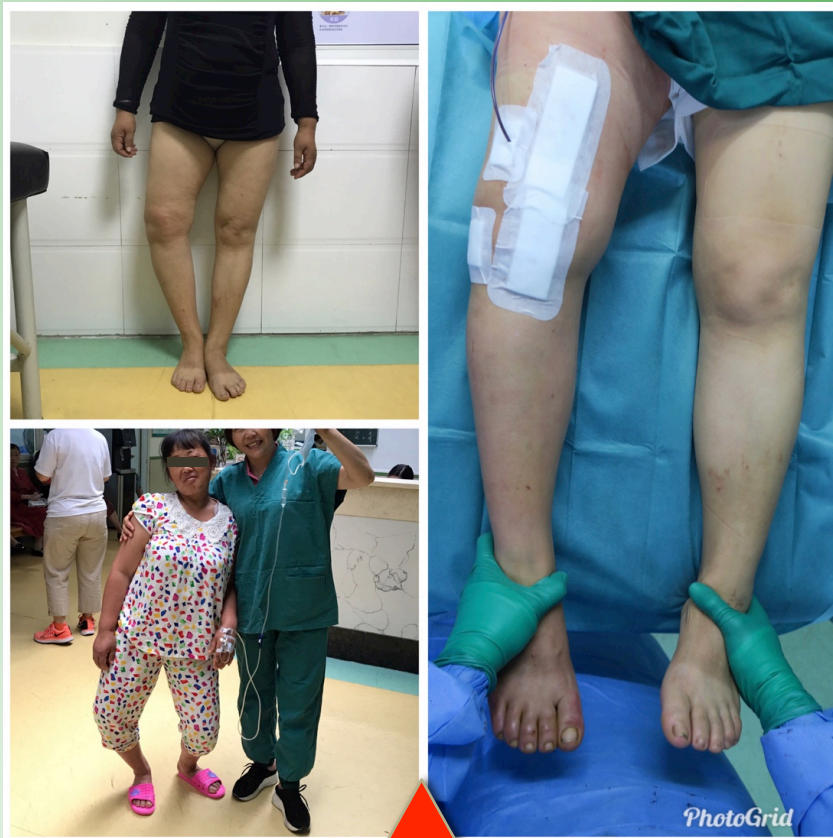

右膝骨折後變形，手術後膝內翻已經改善了。 Lady developed varus deformity of right knee after fracture. The deformity was corrected after surgery.



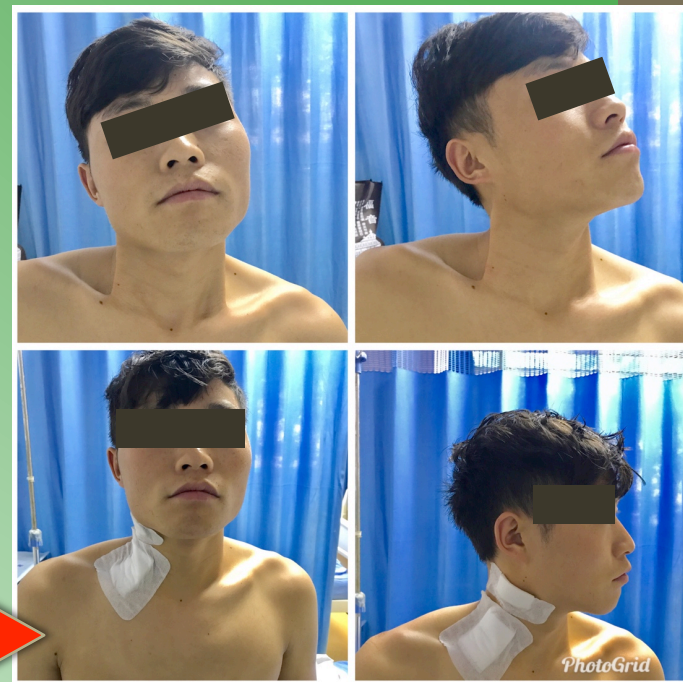

先天性斜頸病人，手術前(下圖)兩肩一高一低，頸部左旋轉有限。術後兩肩是同一高度，旋轉亦進步了。

Patient with congenital muscular torticollis. Before the surgery the shoulders are uneven and the rotation of the neck to the left was limited. After surgery the shoulders are even and rotation much improved.

四川瀘州骨科隊

Orthopedic Team
Luzhou, Sichuan

9.6.2019 – 15.6.2019

