



物理治療師在診所及病人家中教導康復運動。
Physical therapist giving instructions to patients at clinic and at home on rehabilitation exercises.



庫爾德斯坦 骨科覆診隊

Kurdistan Orthopedic Follow-up Team

May 2022



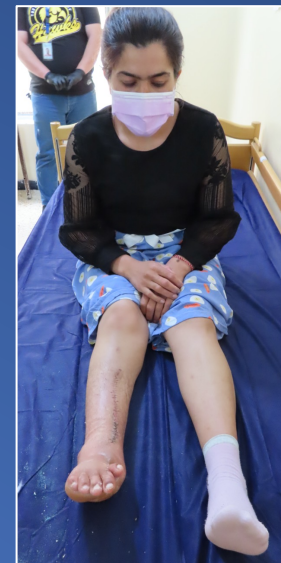

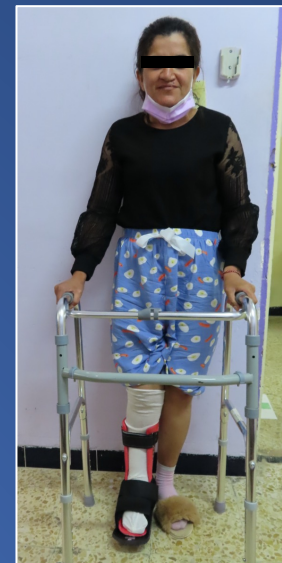

手術前，病人右小腿嚴重內旋，經過截骨手術後位置已經回復正常。
Before surgery, patient had severe internal rotation of the right leg. After osteotomy surgery, the alignment of the leg is normal.

難民營中嬉戲的小孩。
Children playing in refugee camp.



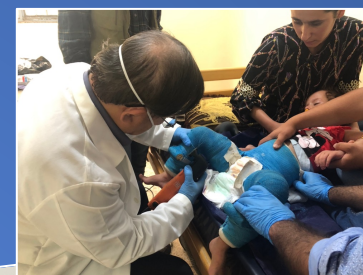

拆石膏。
Removing cast.

天鄰義工在覆診診所與滿心歡喜的病人和家人合照。
HIS Foundation volunteers had photos with happy patients and families.



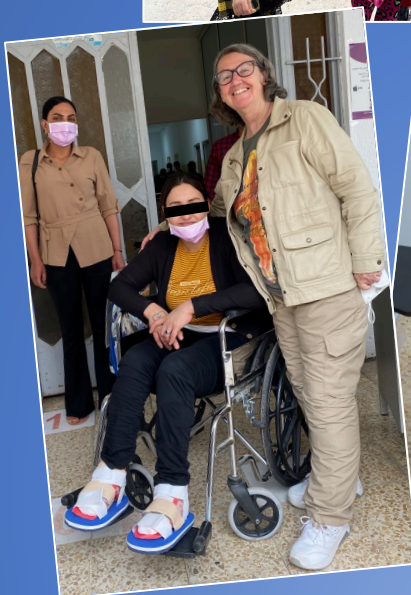

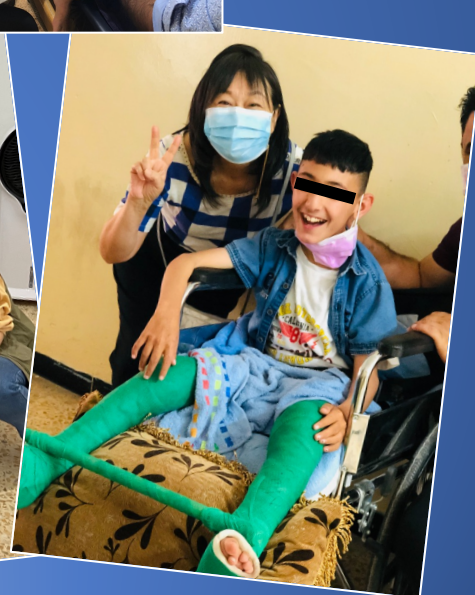

www.his-foundation.org
HISFound@aol.com