

(左圖) 三歲女孩左髖關節有半 脱位現象·手術把位置復元及 打石膏固定。 天鄰檔案: 隊員26人

(Left) A 3-year-old girl with subluxation of the left hip. The hip was reduced surgically, and patient was put in a hip spica.

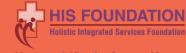

HIS File:

26 team members, 83 out-patients, 29 surgery patients, 29 braces, 1 above-knee prosthesis.

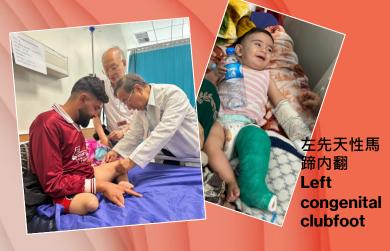

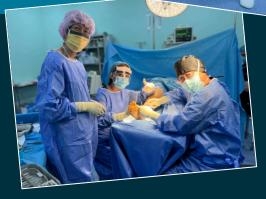

庫爾德斯坦醫療短宣

Short-term Medical Mission to Kurdistan

www.his-foundation.org HISFound@aol.com

6 to 12/9/2023

